CBI Featured Image – Winter, 2022

Courtesy of Claudia Salazar, Ph.D. Student, Rowland Lab, Department of Neurosurgery

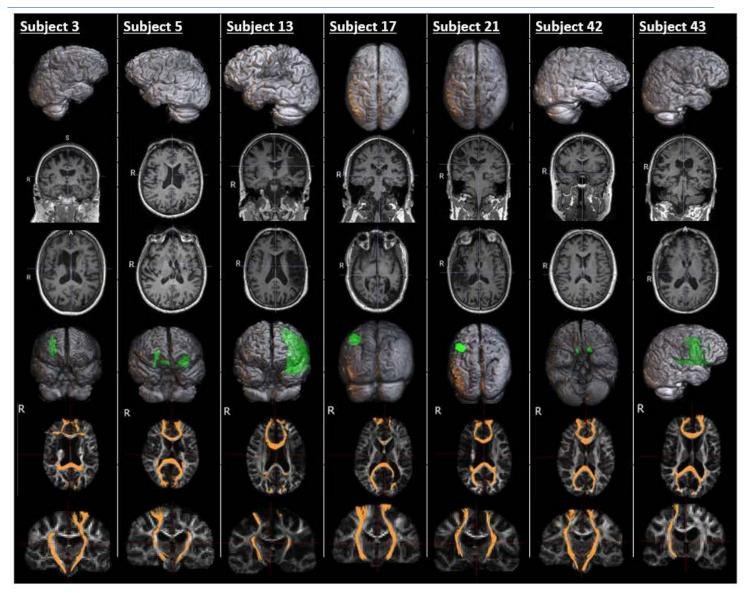

Chronic stroke patients with a variety of stroke lesion-types and locations. The first row shows brain segmentations. The second and third row are structural MRI scans of our patients. The fourth row shows the drawn lesions. The last two rows show the compromised corticospinal tracts.