



1

Disclosures

- Dr. Mark Wax – has a financial disclosure as follows: Consultant with Cooper Medical, he does not have any non-financial disclosures.
- Dr. Michael Bobian - does not have any financial or non-financial disclosures
- Dr. John Kaczmar – has financial disclosures as follows: Advisory Board with Regeneron, EMD Serono*, Bicara Therapeutics; Consultant with PDS Biotechnology, Bicara Therapeutics; Travel with Regeneron, he does not have any non-financial disclosures.
- Dr. Dauren Adilbay – has financial disclosures as follows: Consultant with Evergreen Theragnostic Inc, he does not have any non-financial disclosures.

*Indicates the relationship has ended.

2

Panelists



Barry Horta, MD
Director, Head and Neck Oncology – Division of Hematology/Oncology, Solid Tumor Section
Head, Associate Director for Clinical Research



Robert Amlitz, MD
Professor and Program Director for the Radiation Oncology Fellowship Program
Debra A. Wilson, MD, Chairman, Professionalism in Radiation Therapy, University of Florida



John Kaczmar, MD
Assistant Professor, Department of Medicine,
Director of Phase I trials, Putney Cancer Center,
MUSC



Michael Bobian, MD
Assistant Professor, Department of Otolaryngology



Dauren Adilbay, MD, PhD
Assistant Professor, Department of Otolaryngology,
MUSC

3

Case 1

- 57yo M, right neck carcinoma of unknown primary
- No medical history, non-smoker
- Large lingual and palatine tonsils
- Palpable node in the right neck, mobile, about 2cm
- FNA c/w SCCa, HPV ISH positive.
- CtDNA strong positive

4

Case 1



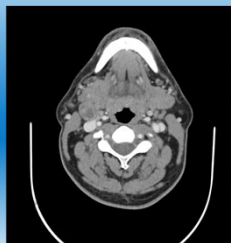

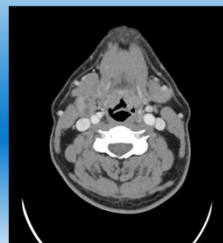

5

Case 1

- What do you do now?

6

Case 1

- Underwent workup, including TORS for CUP
- Primary site found in ipsilateral palatine tonsil
- Underwent ND as well
- Final path- 8mm primary lesion in the right tonsil, 2 positive LNs (2/24), largest 1.6cm. No ENE.
- Post-op ctDNA negative (do you do this?)
- Now what?

7

Case 2- 010324768

- 44yo M, no significant medical history
- Betel nut chewer.
- Presents with large right sided buccal SCCa, invading mandible
- Left buccal space with extensive high grade dysplasia



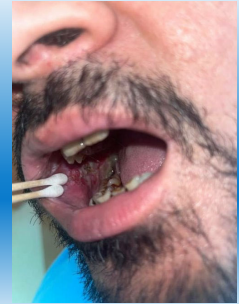

8

Case 2



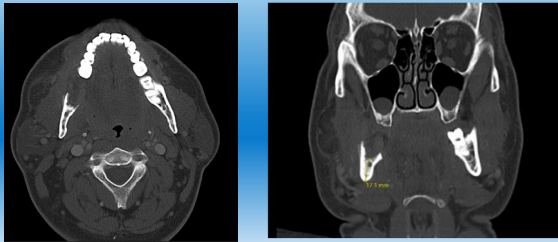

9

Case 2

- Candidate for neo-adjuvant therapy?
- We tried... Getting molecular testing and insurance.
 - How long to wait?
- How do you plan VSP?
- What is the extent of surgery?
 - Primary?
 - Neck?
- Margins in patients with high grade dysplasia

10

Case 3

- 67yo M, h/o CAD, DM, 50 pack year smoker
- Presents to ED for airway concerns, undergoes trach and DL with biopsy showing a large SCCa of the supraglottis.
- PEG placed for 30 lbs wt loss.

11

Case 3



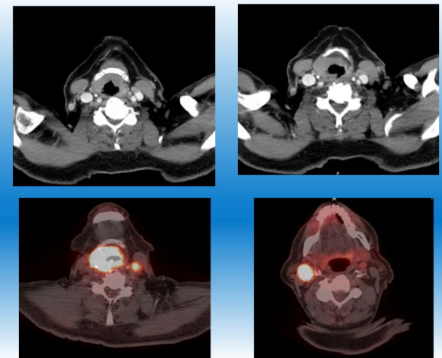

12

Case 3

- Staged T3N2CM0
- How to treat?
- KN689?

13

Case 3

- Refuses surgery
- Recurs 8 months later
- Local recurrence limited to the supraglottis
- Options?
- Refuses Surgery
- Role for re-irradiation? Immunotherapy?



14

Case 4

- 68yo M previous kidney transplant for IgA nephropathy
- PMH: HTN, Chronic heart failure, chronic anemia
- On tacrolimus
- Long h/o recurrent cSCCa
- Now with new cSCCa on central forehead



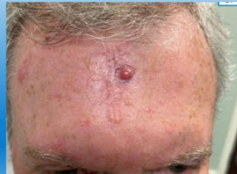

15

Case 4

- Undergoes surgery
- Multiple rounds of positive margins, in all directions, including deep
- Aborted surgery at this stage



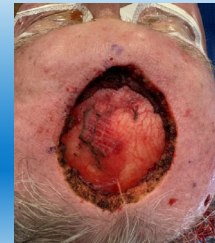

16

Case 4

- Now what?



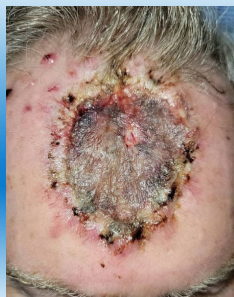

17